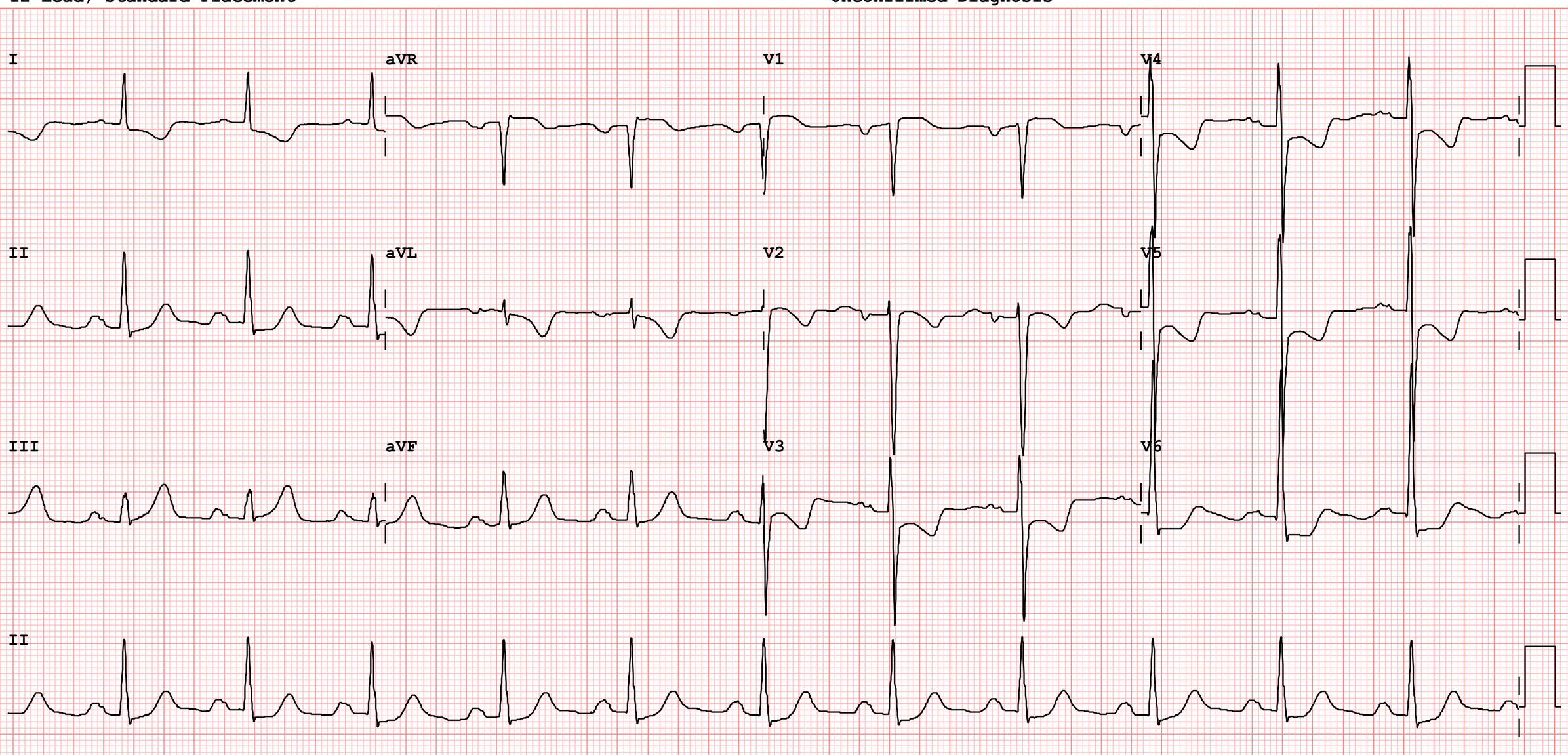
KAMPETA AGAIAH 23/10/2021 15:03:13

80 Years Male SRINIVASA HEART CENTRE,HNK,WGL.

Rate	70	. ATRIAL FLUTTER WITH PREDOMINANT 3:1 AV BLOCK.....A-rate 212, multiple Ps
RR	857	. ABNORMAL R-WAVE PROGRESSION, LATE TRANSITION.....QRS area<0 in V5/V6
PR		. LVH W/ REPOL ABNORMALITIES, POSSIBLE ISCHEMIA.....T <-0.20mV, V1-V3 & LVH
QRSD	96	
QT	408	
QTcB	441	
QTcF	430	
--AXIS--		
P		
QRS	61	
T	118	

- ABNORMAL ECG -

12 Lead; Standard Placement Unconfirmed Diagnosis



Device: Speed: 25 mm/sec Limb: 10 mm/mV Chest: 10.0 mm/mV F 60~ 0.15-150 Hz 100B CL P?